

Retrospective study on the occurrence of porcine circovirus 2 infection and associated entities in Northern Germany

Bjoern Jacobsen, Lars Krueger, Frank Seeliger, Michael Bruegmann, Joaquim Segalés, Wolfgang Baumgaertner

► To cite this version:

Bjoern Jacobsen, Lars Krueger, Frank Seeliger, Michael Bruegmann, Joaquim Segalés, et al.. Retrospective study on the occurrence of porcine circovirus 2 infection and associated entities in Northern Germany. Veterinary Microbiology, 2009, 138 (1-2), pp.27. 10.1016/j.vetmic.2009.02.005 . hal-00490543

HAL Id: hal-00490543 https://hal.science/hal-00490543

Submitted on 9 Jun2010

HAL is a multi-disciplinary open access archive for the deposit and dissemination of scientific research documents, whether they are published or not. The documents may come from teaching and research institutions in France or abroad, or from public or private research centers.

L'archive ouverte pluridisciplinaire **HAL**, est destinée au dépôt et à la diffusion de documents scientifiques de niveau recherche, publiés ou non, émanant des établissements d'enseignement et de recherche français ou étrangers, des laboratoires publics ou privés.

Accepted Manuscript

Title: Retrospective study on the occurrence of porcine circovirus 2 infection and associated entities in Northern Germany

Authors: Bjoern Jacobsen, Lars Krueger, Frank Seeliger, Michael Bruegmann, Joaquim Segalés, Wolfgang Baumgaertner



PII:	\$0378-1135(09)00082-0
DOI:	doi:10.1016/j.vetmic.2009.02.005
Reference:	VETMIC 4361
To appear in:	VETMIC
Received date:	13-8-2008
Revised date:	28-1-2009
Accepted date:	3-2-2009

Please cite this article as: Jacobsen, B., Krueger, L., Seeliger, F., Bruegmann, M., Segalés, J., Baumgaertner, W., Retrospective study on the occurrence of porcine circovirus 2 infection and associated entities in Northern Germany, *Veterinary Microbiology* (2008), doi:10.1016/j.vetmic.2009.02.005

This is a PDF file of an unedited manuscript that has been accepted for publication. As a service to our customers we are providing this early version of the manuscript. The manuscript will undergo copyediting, typesetting, and review of the resulting proof before it is published in its final form. Please note that during the production process errors may be discovered which could affect the content, and all legal disclaimers that apply to the journal pertain.

- 1 Retrospective study on the occurrence of porcine circovirus 2 infection and associated entities
- 2 in Northern Germany
- 3
- 4 Bjoern Jacobsen^{1§}*
- 5 Lars Krueger^{1§}
- 6 Frank Seeliger¹
- 7 Michael Bruegmann¹
- 8 Joaquim Segalés²
- 9 Wolfgang Baumgaertner¹
- 10
- [§]both authors have contributed equally to this article
- ¹Department of Pathology, University of Veterinary Medicine Hannover, Buenteweg 17, D-
- 13 30559 Hannover, Germany
- ¹⁴ ²Centre de Recerca en Sanitat Animal (CReSA) Departament de Sanitat i d'Anatomia
- 15 Animals, Facultat de Veterinària, Universitat Autònoma de Barcelona, 08193 Bellaterra,
- 16 Barcelona, Spain
- 17
- 18 *Corresponding author:
- 19 Dr. Bjoern Jacobsen
- 20 Department of Pathology
- 21 University of Veterinary Medicine Hannover
- 22 Buenteweg 17
- 23 D 30559 Hannover, Germany
- 24 Tel.: ++49-511-9538616
- 25 Fax: ++49-511-9538675
- 26 Email: <u>bjoern.jacobsen@tiho-hannover.de</u>

27 Abstract

28 Porcine circovirus type 2 (PCV 2) represents a widespread, globally occurring pathogen 29 with an increasing number of associated entities. To further elucidate the origin, spread and 30 pathogenesis of PCV2 and associated changes archived material of pigs originating from 31 Northern Germany and submitted for necropsy between 1961 to 1998 were investigated by using *in situ* hybridisation and polymerase chain reaction. PCV2 was first detected in a pig 32 from 1962. However, incidence of detectable viral DNA and occurrence of PCV2-associated 33 34 lesions varied substantially in the following years. The overall incidence of PCV2 infection 35 was low between 1961 and 1984 (0 to 11.7 %) and increased between 1985 and 1998 (14.3 to 53.3 %). PCV2-associated pathological changes including postweaning multisystemic wasting 36 37 syndrome (PMWS) and most likely porcine dermatitis and nephropathy syndrome (PDNS) 38 were first observed in 1985. Selected sequence analyses of PCV2 DNA segments revealed 39 high homology with current virus strains. In summary, findings showed that PCV2 has been 40 present in the pig population in Northern Germany since 1962. This represents worldwide the 41 earliest report about the detection of the PCV2 genome in pigs. Associated lesions such as 42 PMWS and PDNS were not observed before 1985, indicating that virus infection alone does 43 not seem to be sufficient enough to trigger the development of associated entities. Limited sequence analysis revealed no changes in the viral genome thus suggesting that other factors 44 45 including environmental changes or co-infections with other agents might play a contributing 46 role in the altered virulence of this pathogen and the occurrence of PCV2-associated lesions.

47

48 Keywords

49 Porcine circovirus type 2; *in situ* hybridisation; retrospective study; postweaning
50 multisystemic wasting syndrome; porcine dermatitis and nephropathy syndrome

51

52 **1. Introduction**

53 Porcine circoviruses (PCV), members of the family Circoviridae, are composed of non-54 enveloped viruses with a single-stranded circular DNA (ICTVdB Management, 2006). Two 55 genetically and antigenically different viruses, PCV1 and PCV2, can be distinguished. PCV1 56 was first described 1974 as a contaminant of a porcine kidney cell line (PK 15) and is 57 regarded as being nonpathogenic (Tischer et al. 1986). In 1991 a "postweaning multisystemic wasting syndrome" (PMWS) was reported in Canadian pigs (Harding and Clark, 1998). PCV2 58 59 was isolated in association with PMWS and the Koch's postulates were fulfilled (Ellis et al., 60 1998; Ellis et al., 1999). In the late 1990s, reports of similar disease outbreaks in several countries including France and Spain followed and both diseases as well as PCV2 infection 61 62 are now found worldwide (Segalés et al., 2005). The first isolation of PCV2 in Germany in 63 association with PMWS was reported in 1998 (Hinrichs et al., 1999). PCV2 is nowadays 64 highly prevalent in swine herds worldwide and infection is often subclinical (Harding et al., 2004). Recent studies indicate the presence of at least two PCV2 genotypes associated with 65 66 different pathogenic potential (Grau-Roma et al., 2008). However, PCV2 has also been 67 associated with various clinical disease syndromes in swine including PMWS, porcine 68 dermatitis and nephropathy syndrome (PDNS) as well as enteritis, proliferating and 69 necrotising pneumonia (PNP), encephalopathy, congenital tremor and reproductive disorders 70 (Ellis et al., 1999; Harding et al., 2004; Segalés et al., 2004). PMWS is characterised 71 clinically by wasting, dyspnoea, and lymphadenopathy and maybe associated with diarrhoea, 72 pallor, and jaundice (Harding et al., 2004; Rosell et al., 1999). The most prominent 73 histological lesions in PMWS occur in lymphoid organs and consist of extensive lymphocytic 74 depletion, infiltration of macrophages, few multinucleated giant cells, and botryoid basophilic 75 cytoplasmic inclusion bodies. PCV2 antigen and DNA has been demonstrated by 76 immunohistochemistry and/or *in situ* hybridisation (ISH) in various organs in the cytoplasm 77 of macrophages, multinucleated giant cells, dendritic cells in lymphoid tissues, alveolar

78 macrophages, Kupffer cells, and, to a lesser extent, epithelial cells in the lungs, liver, 79 pancreas, and kidneys. Endothelial cells in several organs, including lymph nodes and spleen, 80 are rarely positive for PCV2 (Opriessnig et al., 2006, Rosell et al., 1999). Although vascular 81 lesions are not prominent in PMWS, vasculitis is the hallmark of PDNS (Segalés et al., 2004). 82 Lesions in PDNS are characterised primarily by a cutaneous and subcutaneous necrotising 83 vasculitis as well as glomerulonephritis and are likely to be mediated by immune complex 84 depositions (Sierra et al., 1997). The responsible antigen or antigens triggering this immune 85 complex-mediated disorder is currently unknown. A wide spectrum of factors including 86 drugs, chemicals, food allergens, endogenous antigens, and infectious agents must be considered (Drolet et al. 1999). At present, the role of infectious agents has been suspected 87 88 more than other factors; among them, PCV2 and porcine respiratory and reproductive 89 syndrome virus (PRRSV) are considered the most likely causative agents (Rovira et al., 2002; 90 Segalés et al., 2004; Thibault et al., 1998). However, to date PCV2 antigen has not been 91 detected within PDNS vascular lesions (Segalés et al., 2004). 92 The increasing reports of new PCV2 associated lesions and syndromes including enteritis, PNP, encephalopathy, cardiovascular lesions, reproductive disorders, and congenital 93 94 tremor raised the question, whether these findings represent truly new emerging entities 95 directly or indirectly associated with PCV2 infection (Opriessnig et al., 2006; Seeliger et al., 96 2007; Segalés et al., 2004). 97 The aim of this study was to determine the presence of PCV2 and associated lesions in 98 archived paraffin-embedded material prior to the first report from 1998 in Northern Germany. 99 100 2. Material and methods 101 2.1. Case selection

Out of 18,855 necropsied pigs originating from Northern Germany between 1998, the
 year of the first description of PMWS in Germany, and 1961 (excluding the years 1987-1990)

104 and 1992-1995), 445 animals, at least 10 pigs per year, were randomly selected for the present 105 study. Material earlier than 1961 was unfortunately not available in the department archive. 106 The criteria for selection included age (between 4 and 16 weeks), weight (under 50 kg), 107 clinical signs, as well as gross and histological findings such as lymph node enlargement, 108 lymphocytic depletion in lymphoid tissues, interstitial pneumonia, and interstitial nephritis. In 109 addition, the availability of formalin-fixed and paraffin-embedded tissues of the lymph nodes, spleen, ileum, lung or tonsil was a further requirement. However, not all tissues were 110 111 available in each case. 112 Results of previous virological investigations including classical swine fever virus 113 (CSFV) and porcine herpesvirus 1 (PHV-1, Aujeszky's disease) were included. Haematoxylin 114 and eosin (HE) stained sections from all available organs were investigated for 115 histopathological changes. 116 117 2.2. In situ hybridisation 118 DNA in situ hybridisation (ISH) to detect PCV2 and PCV1 DNA was carried out as 119 described (Rosell et al., 1999; Seeliger et al., 2007). Digoxigenin-labeled, oligonucleotide 120 DNA-probes of 41 basepairs (bp) was designed based on the sequence of the PCV2 and 121 PCV1 open reading frame 1 (ORF1; GenBank accession number AF027217 and NC001792, 122 respectively; Tab. 1). Briefly, tissue sections were dewaxed in xylene, hydrated in graded 123 ethanol and washed in ultrapure, pyrogen-free, DEPC-treated water. After proteolytic 124 digestion, postfixation, acetylation, and prehybridisation, hybridisation was performed 125 overnight in a moist chamber at 56°C with a probe concentration of 100 ng/ml. The detection 126 system consisted of an anti-DIG antibody conjugated with alkaline phosphatase and the 127 substrates nitroblue tetrazoliumchloride (NBT) and 5-Bromo-4-chloro-3-indolyl phosphate 128 (BCIP, X-phosphate), which yielded a bluish precipitate. Formalin-fixed and paraffin-129 embedded pellets from PK15 cells either infected or non-infected with PCV2 or PCV1 as well

as a PCV2 positive and non-infected juvenile pig served as positive and negative controls(Seeliger et al., 2007).

132

133 **2.3. Polymerase chain reaction and sequencing**

134 For detecting the PCV2 genome, DNA was isolated from formalin-fixed and paraffin-135 embedded tissue using E.Z.N.A® Tissue DNA Mini Kit (PeqLab Biotechnology, Germany) 136 according to the manufacturer's instructions. Additionally, polymerase chain reaction (PCR) 137 using three different primer pairs was performed as described (Ellis et al., 1999; Kim and 138 Chae, 2001). The first two primer pairs targeted amplicons of 481 bp and 225 bp length of the 139 ORF2 and the third pair generated an amplicon of an expected length of 66 bp localised 140 within the ORF1 (Tab. 1). For the latter an optimised protocol with more stringent conditions 141 was applied to exclude PCV1 detection. Hereby, an initial denaturation step for 4 minutes at 142 94°C, followed by 39 cycles denaturation at 94°C for 1 minute, annealing at 56°C for 50 143 seconds, and elongation at 72°C for 30 seconds was used. The reaction ended with a final 144 extension step at 72°C for 10 minutes. Amplicons were visualised by standard gel 145 electrophoresis on a 2% agarose gel. Positive DNA fragments of specific size were cut out 146 from the gel, purified by using a commercial kit (Nucleobond, Macherey & Nagel, Germany) 147 and submitted for sequencing. The latter was performed according to the method of Sanger 148 with fluorescent-labelled BigDye Terminator sequencing kit using automatic sequencers 149 (Applied Biosystems, USA) by an external laboratory (SEQLAB, Germany). Sequences were 150 analysed with LAGLIN online version (http://www.ch.embnet.org) to confirm the identity of 151 the obtained sequences. The CLUSTAL W online version 152 (http://www.ebi.ac.uk/clustalw/index.html) for comparative alignments was used and data 153 were submitted to DDBJ/EMBL/GenBank database (GenBank accession numbers EU158773,

154 EU158774, EU158775). Formalin-fixed and paraffin-embedded pellets from PK15 cells

155	either infected	or non-infected	with PCV2 or	PCV1 as well	as a PCV2	positive and non-
-----	-----------------	-----------------	--------------	--------------	-----------	-------------------

156 infected juvenile pig served as positive and negative controls (Seeliger et al., 2007).

157 Statistical analysis for a correlation between detection of PCV2 DNA and histological

- lesions was performed using Fisher's exact test with significance at $p \le 0.05$.
- 159

160 **3. Results**

161 **3.1. Case selection**

162 The selection criteria, met by 445 randomly selected animals, resulted in the

163 investigation of about 10 to 21 pigs per year (on average 15) with a mean body weight of

164 21.9 kg (ranging from 2.5 to 50 kg) and a mean age of 9.7 weeks (ranging from 4 to

165 16 weeks). However, not all organs were available for each case (lung: n = 305; liver: n =

166 157; lymph node: n = 138; spleen: n = 103; intestine: n = 102; kidney: n = 89; brain: n = 49;

167 heart: n = 29; tonsils: n = 2).

168

169 **3.2.** *In situ* hybridisation

170 Among these 445 pigs, 37 revealed positive hybridisation signals for PCV2 in at least 171 one organ. The earliest detection of PCV2 in tissue was in the year 1962 with a few positive 172 cells being detected in the spleen and lung tissue (Fig. 1) followed by a positive animal 173 from the year 1964. Only 2.77 % (ranging from 0 to 11.7 %) of the animals were positive for PCV2 (10 of 361 pigs) between 1961 and 1984. Surprisingly, in the years 1985 to 1998 the 174 175 percentage of infected animals increased (27 out of 84 pigs, 32.14 %, ranging from 14.3 % to 176 53.3 %) (Fig. 2). No animal showed positive hybridisation signals with the PCV1-specific 177 probe. PK15 cells infected with PCV1 and PCV2, non-infected cells and various tissues from 178 control pigs showed positive and negative results as expected. 179 Hybridisation signals were most frequently found within the lung (24 out of 305;

180 7.87 %), followed by the intestine (13 out of 102; 12.75 %), lymph node (12 out of 138;

181 8.70 %), spleen (8 out of 103; 7.77 %), kidney (8 out of 89; 8.99 %), liver (6 out of 157;

182 3.82 %), heart (3 out of 29; 10.34 %), brain (3 out of 49; 6.12 %) and tonsil (1 out of 2;

183 50 %). PCV2 DNA was found most frequently in the lymph node (12 out of 12; 100 %), heart

184 (3 out of 3; 100 %), lung (24 out of 29; 82.7 %), intestine (11 out of 14; 78.6 %) and spleen (8

185 out of 11; 72.7 %). Overall, fewer PCV2 positive organs were found between 1961 and 1984

186 compared to 1985 to 1998 (Fig. 3). The signals were found predominantly within

187 macrophages varying from single to numerous positive cells. Other cells with positive

188 hybridisation signals include alveolar macrophages, endothelial cells of blood vessels,

189 fibroblasts and -cytes, Kupffer cells, hepatocytes, and tubular epithelial cells of the kidney.

190

191 **3.3. Histology**

192 Microscopically, PCV2 positive as well as PCV2 negative animals exhibited a variety of pathological lesions including lymphohistiocytic interstitial pneumonia, suppurative 193 194 bronchopneumonia, lymphocytic depletion in the spleen and lymph nodes, infiltration of 195 lymph nodes with histiocytes, lympho-histiocytic interstitial hepatitis and nephritis as well as 196 necrotising and fibrinous glomerulonephritis and necrotising dermatitis. 197 Fisher's exact test revealed that interstitial pneumonia (rightsided-p-198 values (p) = 0.0037), hepatitis (p < 0.0001) and nephritis (p < 0.0001), infiltration of lymph 199 nodes with histiocytes (p = 0.0128), and necrotising and fibrinous glomerulonephritis 200 (p = 0.007) were found significantly more frequently in PCV2-infected pigs 201 $(p \le 0.05 = significant)$. Only interstitial hepatitis and nephritis were significantly associated 202 with PCV2 infection prior to 1985 (Fig. 4). However, no virus was detectable in the lesions 203 within these kidneys, though some animals exhibited PCV2 DNA intralesionally in the liver. 204 Other PCV2 associated lesions as described for PDNS or PMWS were not found in pigs 205 positive for PCV2 prior to 1985. In contrast, lymphocytic depletion, histiocytic infiltration,

206 cytoplasmic inclusion bodies, multinucleated giant cells and interstitial pneumonia were

207	observed in pigs infected with PCV2 from 1985 onwards. Four of these animals displayed
208	changes characteristic for PMWS with intralesional detection of PCV2. The first animal
209	originated from 1985, one from the year 1996 and two from the year 1998 (Fig. 5).
210	Additionally, three animals exhibited lesions resembling PDNS showing ulcerative dermatitis
211	with vasculitis, and fibrinous and necrotising glomerulonephritis (Fig. 6). Though only few or
212	no cells were positive for PCV2 within the lesions, viral DNA was detected within the lymph
213	nodes, lungs and spleen of these animals. The first animal displaying such alterations also
214	originated from 1985 and the other two from the year 1998.
215	
216	3.4. Polymerase chain reaction and sequencing
217	In order to substantiate the ISH findings, PCR for PCV2 and PCV1 with different
218	primer pairs was performed. The PCR specific for PCV2 revealed 481 and 225 bp long
219	amplicons in pigs from the year 1985 onwards. Unfortunately, this PCR design failed to
220	confirm the ISH results prior to the year 1985 probably due to storage-related DNA damage.
221	However, using a third primer pair generating a short 66 bp long amplicon the ISH results
222	could be confirmed including the case from 1962. Sequence analysis of the amplicons of the
223	isolates from 1962 (GenBank accession number EU158774) and 1967 (GenBank accession
224	number EU158775) revealed 98 % and 100 % homology to current PCV2 isolates (GenBank
225	accession number AF027217), respectively. Additionally, sequence analysis of the amplicon
226	of the isolate from 1985 (GenBank accession number EU 158773) revealed 100 % identity to
227	current PCV2 isolates (GenBank accession number AY325515).
228	
229	3.5 Additional results
230	Two of the 37 PCV2 positive pigs exhibited a concurrent infection with the classical

swine fever virus (CSFV). In one animal from the year 1967 the diagnosis was confirmed by

immunofluorescence testing and in the other animal from the year 1985 by virus isolation.

233 The animal from the year 1967 exhibited only mild lesions characterised by infiltration of 234 plasma cells and eosinophilic granulocytes in the lamina propria of the intestine, a mild 235 lympho-histiocytic periportal infiltration in the liver and a mild infiltration with neutrophilic 236 granulocytes in the lymph node. In the latter a mild to moderate amount of PCV2 positive 237 macrophages was detected. The animal from the year 1985 showed a mild vasculitis in the 238 leptomeninx and the spleen, severe lymphocytic depletion in the spleen and lymph node, mild 239 interstitial nephritis and severe necrotising lymphadenitis with PCV2 characteristic 240 cytoplasmic basophilic inclusion bodies. PCV2 was detectable in all organs predominantly in 241 macrophages with numerous positive cells in spleen and lymph node (Fig. 5). This animal 242 represented the first pig with an unusual high PCV2 DNA load at that time point. Similar 243 amounts were only found in pigs of the late 1990s. No animal was infected with PHV-1.

244

245 **4. Discussion**

246 This retrospective study on the occurrence of PCV2 and associated lesions revealed 247 three significant findings: (i) PCV2 infection has been present in the swine population in 248 Northern Germany at least since 1962, (ii) single cases of PMWS and PDNS had already been 249 observed in 1985, and (iii) associated lesions were not detectable prior to 1985. Though PCR, 250 using various primer pairs, confirmed PCV2 infection by demonstrating a 481 and a 225 bp 251 long amplicon of the ORF2 in the samples collected between 1985 and 1998, the same 252 protocol failed to confirm the results of the ISH prior to the year 1985. This may be due to a 253 time-dependent increased DNA-degradation in formalin-fixed and paraffin-embedded tissues 254 (Grierson et al., 2004; Lisowski et al., 2001). Though the PCR with the primer pair for the 255 amplification of a 66 bp long amplicon of the ORF1 was successful, the obtained amplicon 256 could have also originated from PCV1. The primers possess 100% and 80% identity to the 257 PCV1 genome, respectively. The specificity of the PCR for PCV2 was ensured by changing 258 the annealing temperature allowing the detection of PCV2 but not of PCV1 in infected cells

(Ishii and Fukui, 2001). The obtained sequences displayed a 98-100 % homology to other 259 260 PCV2 strains. However, obtained sequences were too short for a concluding statement 261 whether differences in tissue distribution and pathological findings are related to different 262 PCV 2 strains obtained in various decades. Recent studies revealed two PCV 2 genotypes 263 based on differences in the ORF2 with PCV2 genotype 1 possibly being more pathogenic 264 than PCV2 genotype 2 (Grau-Roma et al., 2008). In addition, a Danish study showed a 265 temporally genotypic shift of PCV2 within a pig population from a third PCV2 genotype, 266 termed PCV 2 genotype 3, via the known PCV2 genotype 2 towards PCV2 genotype 1 267 (Dupont et al., 2008). Unfortunately, in the present study used primers were not able to detect 268 PCV2 within tissues obtained prior to 1985. Therefore, possible differences with respect to 269 different PCV 2 genotypes could not be investigated. The PCV2 sequence from a pig from 1985 displayed a sequence similar to PCV2 genotype 2 (primer pair p285/p286; GenBank 270 271 accession number EU 158773). 272 The year 1962 represented the earliest confirmed detection of PCV 2 worldwide. 273 Although tissue samples collected before 1961 were not available, it seems reasonable to assume that PCV2 was already present in the pig population prior to this time point. 274 275 In previous investigations the earliest detection of PCV2 in archived formalin-fixed 276 material originated from the 1970s in the UK using TaqMan®-PCR and 277 immunohistochemistry; however, no information was provided as to whether tissues 278 displayed histological lesions (Grierson et al., 2004). In Swiss archived material the earliest 279 PCV2 infection was found in 1986 by using immunohistochemistry with the earliest 280 histopathological lesions typical for PMWS in 1986 (Staebler et al., 2005). Similarly, a study 281 from Spain revealed the presence of PCV2 in archived material from 1985 onwards, and the 282 occurrence of typical PMWS lesions as early as 1986 (Rodriguez-Arrioja et al., 2003). 283 The first animal showing light microscopic characteristics of PMWS originated from 284 1985 in the present study; at least 10 years prior the first reported description of this entity in

Germany (Hinrichs et al., 1999). In Canada the disease has been known since the early 1990s,
but the association to PCV2 was first reported in 1998 (Ellis et al., 1998).

287 Two pigs infected with PCV2 exhibited a co-infection with CSFV. One animal from 288 1985 revealed a high virus load of PCV2 in various organs. Lesions consisting of vasculitis, 289 lymphadenitis with botryoid cytoplasmic inclusion bodies, and interstitial nephritis were 290 present. These pathologic changes differed substantially from other PCV2-infected pigs 291 during this time period. The altered type of lesions indicates that coinfection with CSFV 292 seemed to play a substantial role in the development of increased PCV2-associated changes. 293 Though pathological alterations in CSF include vascular changes with lymphocytic 294 perivascular cuffing (Jones et al., 1997), it remains unclear whether observed lesions are due 295 to the infection with CSFV or PCV2 or a combination of both. However, the high virus load 296 of PCV2 indicates an exacerbation of the infection in combination with CSF.

The presented data show a sudden increase in the incidence of PCV2 infection from 2.77% to 32.14% between 1962-1984 and 1985-1998, respectively. It remains unclear which factors contributed to this increased appearance of PCV2 infection and associated lesions. The first reports of PCV2 and associated lesions occurred almost simultaneously on both sides of the Atlantic (Ellis et al., 1998; Hinrichs et al., 1999). This suggests that PCV2 was already within the pig population for a long time, and possible similar or different changes may have contributed to the increased virulence of PCV2 on both continents.

It is well established that various risk factors contribute to exacerbating PCV2 infection and the development of associated lesions. These include infections with PPV, PRRSV, swine influenza virus, and *Mycoplasma* (*M.*) *hyopneumoniae* as well as vaccination against PRRS and mycoplasma (Elbers et al., 2006; Ellis et al., 2004). In 1984 there was an outbreak of CSF predominantly in the northern part of Germany leading to a large-scale vaccination to control the epidemic (Pittler et al., 1986). Whether the epidemic infection as well as the vaccination had an impact on PCV2 incidence and pathogenesis remains speculative but must be

considered. Whether vaccination against *M. hyopneumoniae*, commercially available since
1992, also played a role in the increased PCV2 prevalence and lesion development remains
speculative. In the same time period other nowadays important swine diseases were noticed
for the first time including PRRS (Dea et al., 1992; Wensvoort et al., 1991) or increased in
prevalence such as proliferative enteropathy due to *Lawsonia intracellularis* (Kroll et al.,
2005).

In summary, the presented data revealed that PCV 2 infection could be detected as early as 1962 in pigs and associated lesions such as PDNS and PMWS were already observed in 1985. Whether increased virus spread and pathogenecity are due to environmental factors, changes in the genetic make-up of the virus or host or due to immunomodulatory effects needs to be investigated in further studies.

322

323 Acknowledgments

The authors acknowledge the excellent technical assistance of Danuta Waschke, Petra
Grünig and Bettina Buck. PCV2– and PCV1-infected PK15 cells were kindly provided by
Gerad Wellenberg, ID Lelystad, Instituut Dierhouderij en Diergezondheid, the Netherlands.

329 **References**

- 330 Dea, S., Bilodeau, R., Athanassious, R., Sauvageau, R.A., Martineau, G.P., 1992. Isolation of
- the porcine reproductive and respiratory syndrome virus in Quebec, Can. Vet. J. 33,552-553.
- Drolet, R., Thibault, S., Thomson, J.R., Done, S.H., 1999. Porcine dermatitis and nephropathy
 syndrome (PDNS): an overview of the disease, J. Swine Health Prod. 6, 283-285.
- 335 Dupont, K., Nielsen, E.O., Baekbo, P., Larsen, L.E., 2008. Genomic analysis of PCV2
- isolates from Danish archives and a current PMWS case-control study supports a shift ingenotypes with time, Vet. Microbiol. 128, 56-64.
- Elbers, A.R., de Jong, M.F., Wellenberg, G.J., 2006. Risk factors for clinical signs of PMWS
 and PDNS in pigs in The Netherlands: a case-control study, Tijdschr. Diergeneeskd.
- 340131, 318-325.
- 341 Ellis, J., Hassard, L., Clark, E., Harding, J., Allan, G., Willson, P., Strokappe, J., Martin, K.,
- 342 McNeilly, F., Meehan, B., Todd, D., Haines, D., 1998. Isolation of circovirus from
- 343 lesions of pigs with postweaning multisystemic wasting syndrome, Can. Vet. J. 39, 44-
- 344 51.
- 345 Ellis, J., Krakowka, S., Lairmore, M., Haines, D., Bratanich, A., Clark, E., Allan, G., Konoby,
- 346 C., Hassard, L., Meehan, B., Martin, K., Harding, J., Kennedy, S., McNeilly, F., 1999.
- Reproduction of lesions of postweaning multisystemic wasting syndrome in gnotobiotic
 piglets, J. Vet. Diagn. Invest. 11, 3-14.
- 349 Ellis, J., Clark, E., Haines, D., West, K., Krakowka, S., Kennedy, S., Allan, G.M., 2004.
- 350 Porcine circovirus-2 and concurrent infections in the field, Vet. Microbiol. 98, 159-163.
- 351 Grau-Roma, L., Crisci, E., Sibila, M., López-Soria, S., Nofrarias, M., Cortey, M., Fraile, L.,
- 352 Olvera, A., Segalés, J., 2008. A proposal on porcine circovirus type 2 (PCV2) genotype
- definition and their relation with postweaning multisystemic wasting syndrome
- 354 (PMWS) occurrence, Vet. Microbiol. 128, 23-35.

- 355 Grierson, S.S., King, D.P., Sandvik, T., Hicks, D., Spencer, Y., Drew, T.W., Banks, M., 2004.
- 356 Detection and genetic typing of type 2 porcine circoviruses in archived pig tissues from

357 the UK, Arch. Virol. 149, 1171-83.

- 358 Harding, J. and Clark, E., 1998. Recognizing and diagnosing postweaning multisystemic
- 359 wasting syndrome (PMWS), Swine Health Prod. 5, 201-203.
- 360 Harding, J.C., 2004. The clinical expression and emergence of porcine circovirus 2, Vet.

361 Microbiol. 98, 131-135.

- 362 Hinrichs, U., Ohlinger, V.F., Pesch, S., Wang, L., Tegeler, R., Delbeck, F.E.J., Wendt, M.,
- 363 1999. First detection of porcine circovirus type 2 infection in Germany. Tierarztl.
- 364 Umschau 54, 255-258.
- 365 ICTVdB Management (2006). 00.016.0.01. Circovirus. In: ICTVdB The Universal Virus
- 366 Database, version 4. Büchen-Osmond, C. (Ed), Columbia University, New York,
- 367 USA. http://www.ncbi.nlm.nih.gov/ICTVdb/ICTVdB
- Ishii, K. and Fukui, M., 2001. Optimization of annealing temperature to reduce bias caused by
 a primer mismatch in multitemplate PCR, Appl. Environ. Microbiol. 67, 3753-3755.
- Jones, T.C., Hunt, R.D., King, N.W., 1997. Diseases caused by viruses. In: Jones, T.C., Hunt,
- 371 R.D., King, N.W. (eds), Veterinary Pathology. 6th edn., Williams and Wilkins, 1997,
- 372 Baltimore, pp 294-299.
- 373 Kim, J. and Chae, C., 2001. Differentiation of porcine circovirus 1 and 2 in formalin-fixed,
- 374 paraffin-wax-embedded tissues from pigs with postweaning multisystemic wasting
- 375 syndrome by in-situ hybridization, Res. Vet. Sci. 70, 265-269.
- 376 Kim, J., Ha, Y., Chae, C., 2006. Potentiation of porcine circovirus 2-induced postweaning
- 377 multisystemic wasting syndrome by porcine parvovirus is associated with excessive
- 378 production of tumor necrosis factor-alpha, Vet. Pathol. 43, 718-725.

- 379 Kroll, J.J., Roof, M.B., Hoffman, L.J., Dickson, J.S., Harris, D.L., 2005. Proliferative
- 380 enteropathy: a global enteric disease of pigs caused by *Lawsonia intracellularis*, Anim.

381 Health. Res. Rev. 6, 173-197.

- LeCann, P., Albina, E., Madec, F., Cariolet, R., Jestin, A., 1997. Piglet wasting disease, Vet.
 Rec. 141, 660.
- 384 Lisowski, A.R., English, M.L., Opsahl, A.C., Bunch, R.T., Blomme, E.A., 2001. Effect of the
- storage period of paraffin sections on the detection of mRNAs by *in situ* hybridization,
 J. Histochem. Cytochem. 49, 927-928.
- 387 Opriessnig, T., Yu, S., Gallup, J.M., Evans, R.B., Fenaux, M., Pallares, F., Thacker, E.L.,
- Brockus, C.W., Ackermann, M.R., Thomas, P., Meng, X.J., Halbur, P.G., 2003. Effect
- of vaccination with selective bacterins on conventional pigs infected with type 2 porcine
 Circovirus, Vet. Pathol. 40, 521-529.
- 391 Opriessnig, T., Janke, B.H., Halbur, P.G., 2006. Cardiovascular lesions in pigs naturally or
- experimentally infected with porcine circovirus type 2, J. Comp. Pathol. 134, 105-110.
- 393 Pittler, H., 1986. Control of the European hog cholera with regard to new European
- 394 Community regulations. Changes in state preventive measures relating to district
- 395 vaccinations, Tierarztl. Prax. 14, 55-65.
- 396 Ramírez-Mendoza, H., Castillo, J.H., Hernandez, J.L., Correa, G.P., Segalés, J., 2006.
- Retrospective Study on Porcine Circovirus Type 2 Infection in Pigs from 1972-2000 in
 Mexico, Proc. IPVS Congress, Copenhagen, Denmark, p. 93.
- 399 Rodriguez-Arrioja, G.M., Segalés, J., Rosell, C., Rovira, A., Pujols, J., Plana-Duran, J.,
- 400 Domingo, M., 2003. Retrospective study on porcine circovirus type 2 infection in pigs
- 401 from 1985 to 1997 in Spain, J. Vet. Med. B. Infect. Dis. Vet. Public Health 50, 99-101.
- 402 Rosell, C., Segalés, J., Plana-Duran, J., Balasch, M., Rodriguez-Arrioja, G.M., Kennedy, S.,
- 403 Allan, G.M., McNeilly, F., Latimer, K.S., Domingo, M., 1999. Pathological,

404	immunohistochemical, and in-situ hybridization studies of natural cases of postweaning
405	multisystemic wasting syndrome (PMWS) in pigs, J. Comp. Pathol. 120, 59-78.
406	Rovira, A., Balasch, M., Segalés, J., García, L., Plana-Durán, J., Rosell, C., Ellerbrok, H.,
407	Mankertz, A., Domingo, M., 2002. Experimental Inoculation of Conventional Pigs with
408	Porcine Reproductive and Respiratory Syndrome Virus and Porcine Circovirus 2, J.
409	Virol. 76, 3232-3239.
410	Sanchez, R., Nauwynck, H., Pensaert, M., 2001. Serological survey of porcine circovirus 2
411	antibodies in domestic and feral pig populations in Belgium, Proc. International
412	Conference of ssDNA viruses of plants, birds and primates, Saint Malo, France, p. 122.
413	Seeliger, F.A., Brugmann, M.L., Kruger, L., Greiser-Wilke, I., Verspohl, J., Segalés, J.,
414	Baumgartner, W., 2007. Porcine Circovirus Type 2-Associated Cerebellar Vasculitis in
415	Postweaning Multisystemic Wasting Syndrome (PMWS)-Affected Pigs, Vet. Pathol. 44,
416	621-634.
417	Segalés, J., Rosell, C., Domingo, M., 2004. Pathological findings associated with naturally
418	acquired porcine circovirus type 2 associated disease, Vet. Microbiol. 98, 137-149.
419	Segalés, J., Allan, G.M., Domingo, M., 2005. Porcine circovirus diseases, Anim. Health Res.
420	Rev. 6, 119-142.
421	Sierra, M.A., Mulas, J.M., Molenbeek, R.F., Maaren van, C., Vos, J.H., Quezada, M., Gruys,
422	E., 1997. Porcine immune complex glomerulonephritis dermatitis (PIGD) syndrome,
423	Eur. J. Vet. Pathol. 3, 63–70.
424	Staebler, S., Sydler, T., Buergi, E., McCullough, K., McNeilly, F., Allan, G., Pospischil, A.,
425	2005. PMWS: an emerging disease identified in archived porcine tissues. Vet J. 170,
426	132-134.
427	Thibault, S., Drolet, R., Germain, M.C., D'Allaire, S., Larochelle, R., Magar, R., 1998.
428	Cutaneous and systemic necrotizing vasculitis in swine, Vet. Pathol. 35, 108-116.

- 429 Tischer, I., Mields, W., Wolff, D., Vagt, M., Griem, W., 1986. Studies on epidemiology and
- 430 pathogenicity of porcine Circovirus, Arch. Virol. 91, 271-276.
- 431 Wensvoort, G., Terpstra, C., Pol, J.M., ter Laak, E.A., Bloemraad, M., de Kluyver, E.P.,
- 432 Kragten, C., van Buiten, L., den Besten, A., Wagenaar, F., 1991. Mystery swine disease
- 433 in The Netherlands: the isolation of Lelystad virus, Vet. Q. 13, 121-130.

کر ر

434

435 Table 1: Primers and probes used for detecting PCV2 and PCV1 DNA from archived material

Designation	Reference	Sequence (5' to 3')	length	Genome position
p196 – PCV2 for	Ellis et al. (1999)	CGGATATTGTAGTCCTGGTCG	481 bp	1094-1114 ^a
p197 – PCV2 rev		ACTGTCAAGGCTACCACAGTCA	481 Up	1570-1549 ^a
p285 – PCV2 for	Kim and Chae (2001)	GATTGTATGGCGGGAGGAGT	225 bp	1286-1305 ^a
p286 – PCV2 rev	Killi and Chae (2001)	ATTGACGACTTTGTTCCCCC	223 Op	1510-1491 ^a
p325 – PCV2 for	(this work)	GCACCCTGTAACGTTTGTCA	66 bp	464-483 ^a
p327 – PCV2 rev	(this work)	ATTTTCCCGCTCACTTTCAA	00 00	529-510 ^a
PCV2 probe	Seeliger et al. (2007)	ССТТССТСАТТАСССТССТССССААСААТААААТААТСААА	41 bp	208-168 ^a
PCV1 probe	Seeliger et al. (2007)	СССТСТТССАААССТТССТСТССССАААСААААТААТСААА	41 bp	195-155 ^b

436 ^aGenBank accession number: AF 027217

437 ^bGenBank accession number: NC 001792

438 for = forward

439 rev = reverse

440

441	Figure Ca	aption
442	Fig. 1:	Positive PCV2 in situ hybridisation (ISH) signals in the lung of a pig from 1962
443		(DNA ISH, bar = 200 μ m). Insert: Positive PCV2-ISH signal in the spleen of the
444		same animal (DNA ISH, bar = $50 \ \mu m$).
445		
446	Fig. 2:	Percentage of PCV2 positive animals between 1961 and 1998 (excluding the years
447		1987-1990 and 1992-1995).
448		
449	Fig. 3:	Percentage of PCV2 in situ hybridisation positive organs of PCV2-infected
450		animals divided into early investigated period (1961-1984), late investigated
451		period (1985-1998) and total period (1961-1998).
452		
453	Fig. 4:	Percentage of virus associated lesions in PCV2 positive pigs: White columns, time
454		period 1961-1984; black columns, time period 1985-1998; PNP = proliferative-
455		necrotising pneumonia; IB, inclusion bodies; lnn., lymph nodes; inf., infiltration;
456		eos., eosinophilic granulocytes; GN, glomerulonephritis.
457		
458	Fig. 5:	Lymph node from a pig from 1985 (co-infected with classical swine fever virus)
459		displaying lesion characteristic for postweaning multisystemic wasting syndrome
460		(PMWS): A. severe lymphocytic depletion and multinucleated giant cells (arrows,
461		HE, bar = 40 μ m); B. botryoid cytoplasmic inclusions (HE, bar = 20 μ m); C.
462		lymphocytic depletion and high PCV2 load (DNA in situ hybridisation,
463		$bar = 50 \ \mu m$).
464		
465	Fig. 6:	Skin (A, B) and kidney (C) from a pig from 1985 with lesions characteristic for
466		porcine dermatitis and nephropathy syndrome (PDNS): A. Skin with ulcerative

467dermatitis and vasculitis; $e = epidermis; c = corium (HE, bar = 200 \ \mu m); B. detail468of A. with lympho-histiocytic vasculitis; L = vessel lumen; w = vessel wall (HE,469bar = 45m); C. Severe fibrinous and necrotising glomerulonephritis and moderate470lymph-histiocytic infiltrates in the adjacent stroma (HE, bar = 50 \ \mu m).$

471

Table 1: Primers and probes used for detecting PCV2 and PCV1 DNA from archived material

Designation	Reference	Sequence (5' to 3')	length	Genome position
p196 – PCV2 for	Ellis et al. (1999)	CGGATATTGTAGTCCTGGTCG	481 bp	1094-1114ª
p197 – PCV2 rev		ACTGTCAAGGCTACCACAGTCA	lorop	1570-1549 ^a
p285 – PCV2 for	Kim and Chae (2001)	GATTGTATGGCGGGAGGAGT	225 bp	1286-1305 ^a
p286 – PCV2 rev		ATTGACGACTTTGTTCCCCC		1510-1491 ^a
p325 – PCV2 for	(this work)	GCACCCTGTAACGTTTGTCA	66 bp	464-483 ^a
p327 – PCV2 rev		ATTTTCCCGCTCACTTTCAA		529-510 ^a
PCV2 probe	Seeliger et al. (2007)	CCTTCCTCATTACCCTCCTCGCCAACAATAAAATAATCAAA	41 bp	208-168 ^a
PCV1 probe	Seeliger et al. (2007)	CCCTCTTCCAAACCTTCCTCTCCGCAAACAAAATAATCAAA	41 bp	195-155 ^b

^aGenBank accession number: AF 027217

^bGenBank accession number: NC 001792

for = forward

rev = reverse

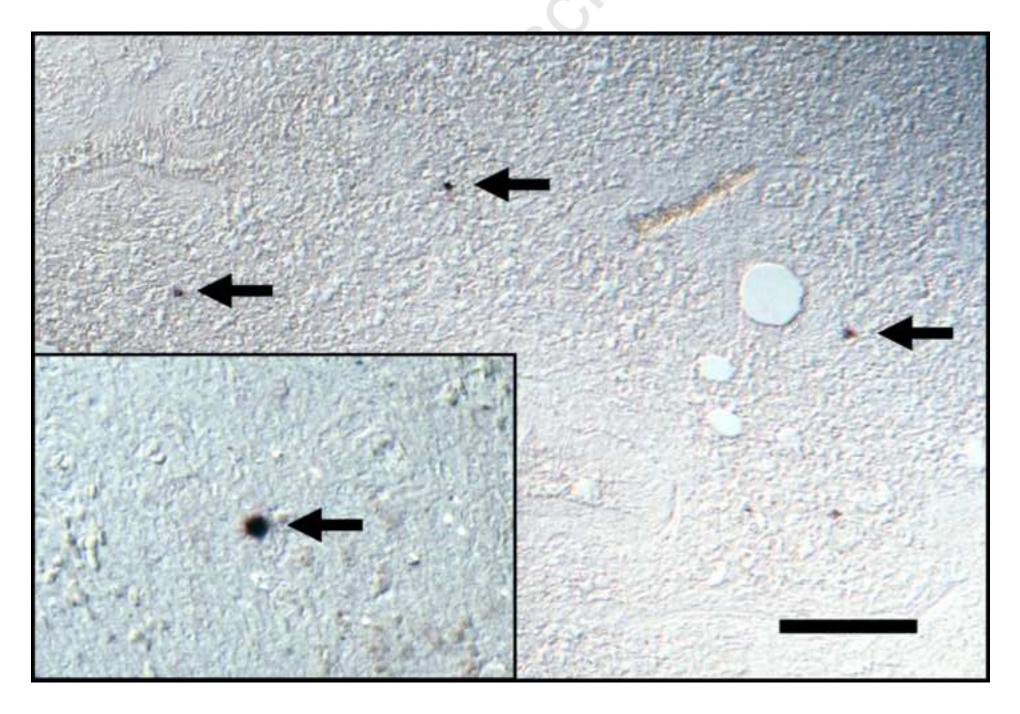

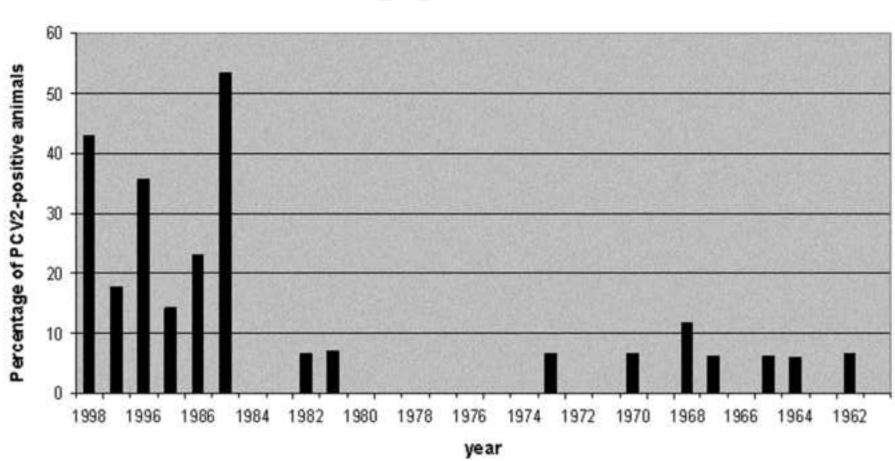

JSCI

Percentage

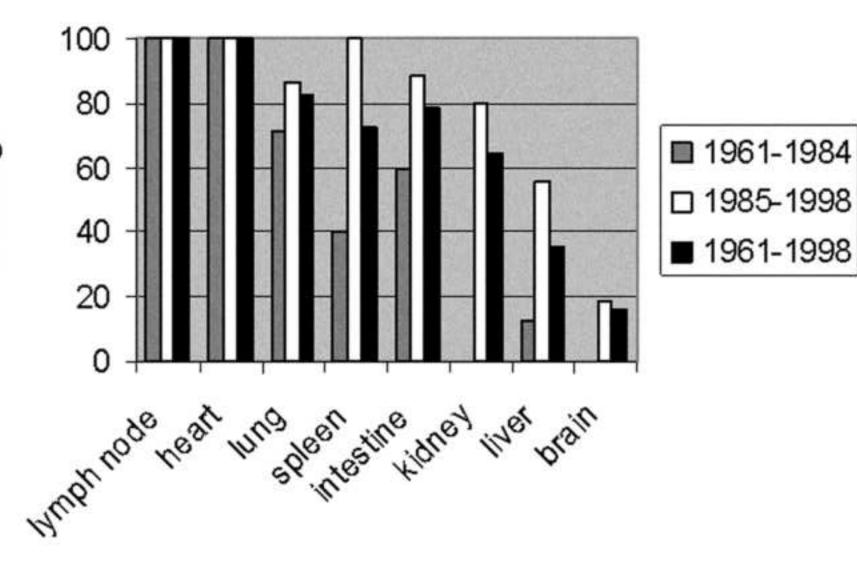

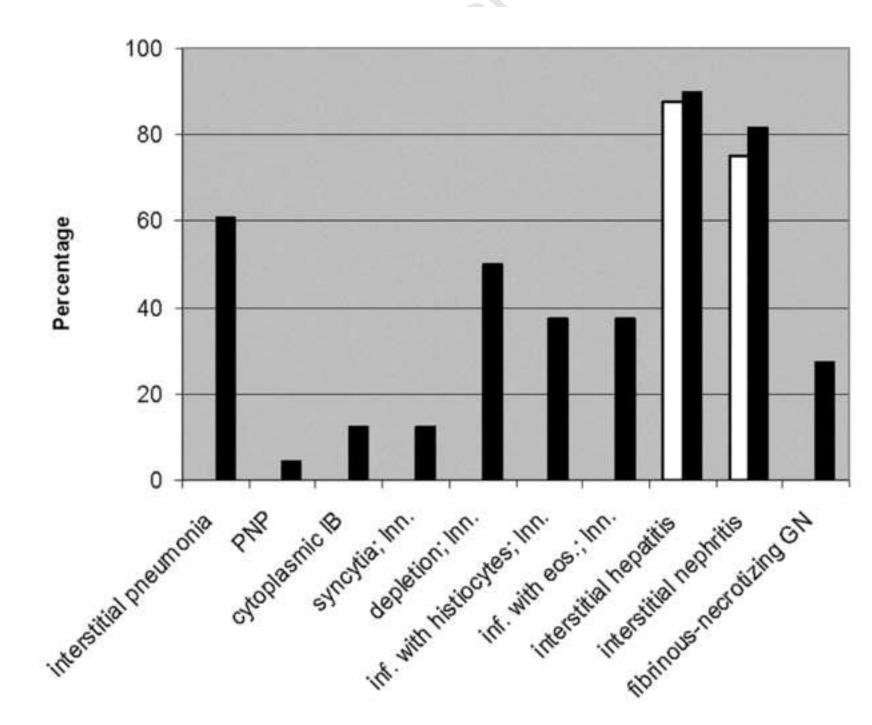

Figure 4









